



Post-operative septic arthritis after arthroscopy: modern diagnostic and therapeutic concepts

Andreas Voss^{1,2} · Christian G. Pfeifer¹ · Maximilian Kerschbaum¹ · Markus Rupp¹ · Peter Angele^{1,2} · Volker Alt¹

Received: 6 January 2021 / Accepted: 26 February 2021 / Published online: 23 March 2021
© The Author(s) 2021

Abstract

Purpose Septic arthritis is a significant complication following arthroscopic surgery, with an estimated overall incidence of less than 1%. Despite the low incidence, an appropriate diagnostic and therapeutic pathway is required to avoid serious long-term consequences, eradicate the infection, and ensure good treatment outcomes. The aim of this current review article is to summarize evidence-based literature regarding diagnostic and therapeutic options of post-operative septic arthritis after arthroscopy.

Methods Through a literature review, up-to-date treatment algorithms and therapies have been identified. Additionally, a supportive new algorithm is proposed for diagnosis and treatment of suspected septic arthritis following arthroscopic intervention.

Results A major challenge in diagnostics is the differentiation of the post-operative status between a non-infected hyper-inflammatory joint versus septic arthritis, due to clinical symptoms, (e.g., rubor, calor, or tumor) can appear identical. Therefore, joint puncture for microbiological evaluation, especially for fast leukocyte cell-count diagnostics, is advocated. A cell count of more than 20.000 leukocyte/μl with more than 70% of polymorphonuclear cells is the generally accepted threshold for septic arthritis.

Conclusion The therapy is based on arthroscopic or open surgical debridement for synovectomy and irrigation of the joint, in combination with an adequate antibiotic therapy for 6–12 weeks. Removal of indwelling hardware, such as interference screws for ACL repair or anchors for rotator cuff repair, is recommended in chronic cases.

Level of evidence IV.

Keywords Joint infection · Complication · Arthroscopy · Antibiotics · Shoulder · Knee · Ankle · Hip · Wrist · Elbow

Introduction

In recent years, arthroscopic interventions have had a revolutionary impact on treating joint pathologies. Due to the technical improvements in arthroscopy, more and more pathologies are treated with a minimally invasive approach enabling the surgeon to have the best view during surgical intervention. As with every surgery, there is always the risk of infection, which has a major impact on the clinical outcome of every patient treated, through an arthroscopic technique.

Even though it is considered to be a rare complication with an overall estimated incidence of less than 1%, the timely diagnosis and treatment of an infected joint is extremely important for successful management [7, 70]. However, an analysis of 15,167 patients after knee and shoulder arthroscopy showed that 37.1% of patients were readmitted within 30 days post-surgery due to an infection, underscoring the importance of post-surgical septic arthritis [82].

Epidemiology and pathophysiology

Shoulder

The infection can evolve via a hematogenous scattering or direct entry into the immune-privileged joint, which will be the focus of this article. Following shoulder

✉ Andreas Voss
andreas.voss@ukr.de

¹ Department of Trauma Surgery, University Medical Center Regensburg, Franz-Josef-Strauss-Allee 11, 93053 Regensburg, Germany

² Sporthopaedicum, Regensburg, Straubing, Germany

arthroscopy with the use of anchors or suture material, germs can find excellent conditions for settlement. [22, 72]. Previous studies have identified significant risk factors for shoulder joint infections, which account for 88% of the patients examined in these studies (Table 1) [6, 13, 42].

Predominantly, shoulder infections are iatrogenic through peri- or intra-articular infiltration, as well as through surgical interventions [29]. There is an increased likelihood of shoulder joint infection in open procedures [24, 38] compared to purely arthroscopic procedures, that have an overall post-operative overall of around 1% [7, 84] and ranges from 0.16 to 2.10%, if it includes revision arthroscopic interventions [11, 54, 55, 58, 76, 84]. Almost all infections with a positive germ cultivation showed the presence of *Cutibacterium acnes* or *Staphylococci*. However, some other germs such as *Pseudomonas aeruginosa*, *Mycobacterium tuberculosis*, and *Actinomyces* have also been reported. There is an ongoing discussion about the use of pre-operative skin disinfectants and whether this has an influence on the post-operative infection rate. Therefore, Saltzmann et al. [61] investigated the use of povidone-iodine and showed an increased colonization in 31% of the cases following skin disinfection, 19% after iodophor-isopropyl alcohol disinfection and 7% after chlorhexidine-isopropyl alcohol disinfection. Additionally, a specific investigation regarding *Cutibacterium acnes* showed a persistence of colonization in 22.8% of the cases after pre-operative skin disinfection, with an increased colonization rate (42.6%) at the end of surgery [69]. In a time-related investigation, the odds ratio for a post-operative infection is 3.6 when surgery takes longer than 45 min with a more protective ratio for shorter interventions [11, 69]. To summarize the findings, the incidence of post-operative infection in shoulder arthroscopy is multifactorial and depends upon the type and time of surgery (primary or revision), and associated risk factors, and may also be influenced by the type of disinfectant,

Elbow joint infections

Despite the shift from open to arthroscopic procedures, the real incidence of infection at the beginning was unknown. Following a comprehensive analysis of 2704 Medicare patients treated with elbow arthroscopy, an incidence rate of 1.5% for deep infections has been reported [17]. There are only limited data regarding risk factors for elbow infection after arthroscopy, compared to knee and shoulder. However, it has been shown that alcohol use, inflammatory arthritis, hypercoagulability, age (> 65 years), diabetes mellitus, intra-articular corticosteroid, and obesity are significant risk factors [17, 81].

Wrist joint infections

Most of the data presented are referred to atraumatic septic arthritis with 2–5 infections per 100,000 in the general population and up to 38 per 100,000 individuals with rheumatoid arthritis [62]. The infection rate after arthroscopy can only be estimated from case series and is reported to be between 0 and 0.6% [8, 36, 67, 68, 83]. One study investigating the complications after wrist arthroscopy of 10,107 patients reported an incidence rate of 0.04% [45]. Furthermore, it has to be mentioned that the authors noted that infections were either not recorded or reported as infrequent [45].

Hip joint infections

Due to multifactorial etiologies of hip pain, intra-articular anesthetic or cortisone injection, as well as the injection of agents for MRI (gadolinium-based contrast agents) or CT have become essential tools in diagnosing hip pathologies. Wang et al. showed that there is a correlation between post-operative infection and pre-operative infiltration [78]. The closer the infiltration is performed prior to the surgical procedure, then the risk of infection increases after hip arthroscopy. The overall infection rate after hip arthroscopy was 1.1% (86/7620) with an elevated infection rate after injection

Table 1 Risk factors of shoulder infection [4, 6, 18, 56] (list not exhaustive)

Alcohol abuse	Drug abuse
COPD	Systemic immunosuppression (medicinal, HIV)
Omarthrosis	Systemic diseases (e.g., Hodgkin's lymphoma, chronic lymphocytic leukemia, rheumatoid arthritis, and gout)
Tuberculosis	Renal failure
Urinary catheter	Obesity
Diabetes mellitus	Menstruation, pregnancy: increased risk of gonorrhea
Smoking	Malnutrition
Hyperuricemia	
Cirrhosis	
i.v. catheter	
Male sex	

Table 2 Independently associated factors with increased infections risk after hip arthroscopy [78]

Pre-operative joint injections	Hemodialysis
Smoking	Obesity
Depression	Inflammatory arthritis
Hyperlipidemia	Coronary artery disease
Hypertension	Hypothyroidism
	Chronic kidney disease

of up to 2.8% with an injection less than 3 months before surgery (rate of control group was 1.1%) [78].

Summarizing the reported incidence for infection after hip arthroscopy in the literature, the rate is between 0 and 1.2%. [16, 20, 23, 26, 32, 34, 47, 53, 57, 75, 78, 79]. Regarding the risk factors for an infection, the reported factors are similar to the risk factors reported for shoulder arthroscopy (Table 2).

Knee joint infections

The overall reported infection rate is between 0.1 and 1.8%. [5, 10, 14, 18, 19, 21, 33, 37, 50, 66, 77]. This includes recent but also older literature. The real rate might be lower, as reported by meta-analysis of Cancienne et al. [19] and Yerasosian et al. [84, 85], who independently investigated the infection rate of over 1,000,000 patients after knee arthroscopy. They identified a post-arthroscopy infection risk between 0.15 and 0.46%, depending upon the cohort and the type of procedure. Additionally, demographic variables and comorbidities such as age (< 65), male gender, morbid obesity (BMI 40+), tobacco use, diabetes mellitus, inflammatory arthritis, congestive heart failure, chronic kidney disease, hemodialysis, hypercoagulable disorder, and depression have been identified as independent risk factors for an infection after knee arthroscopy [19]. Besides the reported incidence and risk factors, there is a lot of information about the germs related to knee infection and *Staphylococcus aureus* is by far the most found bacteria [3, 5, 70]. However, some other germs such as coagulase-negative staphylococci (e.g., *Staphylococcus epidermidis*), MRSA, enterobacteria, streptococci, or fungal pathogens have been reported [3, 5, 70].

A significantly higher rate of post-surgical infections after arthroscopic ACL repair is described for professional athletes compared to amateur athletes [71]. However, papers by our group and others revealed no significant increase in infection rate after ACL reconstruction in professional athletes [12, 44].

Krutsch et al. described sports-related differences in infection rates after ACL injury and reconstruction [44]. Athletes practicing summer outdoor sports (e.g., football) had a significantly higher risk for infection after ACL reconstruction than winter sport athletes [44].

Ankle joint infections

Comprehensive registry analysis are missing, although the overall rate is reported to be between 0.13 and 1.8% [1, 9, 28, 29, 80]. It is even higher in patients who received an intraoperative intra-articular corticosteroid injection with an incidence rate of 3.9% [80].

Diagnosis

The difficulty in the diagnostic approach is to distinguish between a real post-operative septic arthritis and a post-operative hyperinflammation. The classical signs of infection such as joint swelling, reddening, overheating, pain, and limited range of motion (tumor, rubor, dolor, calor, and functio laesa) can be seen, whereas fever (possibly also chills) is more likely to be seen in septic arthritis. The diagnosis may not be obvious and mentioned signs of a joint infection can be masked [50]. Therefore, mild symptoms due to infection can be masked as signs of normal post-operative hyperinflammation [15, 40, 51]. According to Schollin-Borg et al. [64], in 60% of their cases after ACL reconstruction, the diagnosis of infection was missed at the patients' first visit. Specifically, this is the case for patients with an indolent joint infection with non-aggressive or moderately aggressive germs, such as *coagulase-negative Staphylococcus*, and especially with *Cutibacterium acnes* after shoulder arthroscopy [50]. Additionally, gout arthritis should also be excluded, which can be done by the interpretation of blood infection parameters and examination results from joint fluid samples (joint fluid microscopy to confirm or exclude crystals).

After an inspection and palpation, the painful restricted range of motion can be the leading symptom during clinical examination [48]. Additionally, it is essential to distinguish between a joint irritation and a joint infection, especially after previous surgery (Table 3) [65].

Table 3 Criteria for differentiation between joint irritation and joint infection (modified according to [65], CRP = C-reactive protein)

Pro joint irritation	Pro joint infection
Symptoms < 12 h after intervention	Symptoms 12 h to 5 days after the intervention
Joint swelling	General feeling of sickness
No fever	Fever (but not mandatory)
Only a slight increase of CRP	Significant increase of CRP
Leukocytes < 20.000/μl	Leukocytes > 20.000/μl
Normal procalcitonin	Increased procalcitonin
No risk factor (see Table 1)	One or more risk factors

Additional diagnostics

Even if there is little suspicion of an infected joint, blood tests should be initiated. Particular attention should be paid to the determination of the infection parameters such as leukocyte count, C-reactive protein (CRP), and the procalcitonin (PCT). Additionally, kidney and liver parameters should be determined, as they can be helpful to initiate and adapt a later antibiotic therapy. If there are signs of systemic infection, (e.g., fever), blood cultures should be taken at least in 2 pairs—2 aerobic and 2 anaerobic cultures from 2 different sites. However, the informative value of solely chemical blood tests, only shows a low specificity. The sensitivity can be increased by determining interleukin-6 in addition to CRP [65].

By ultrasound examination, a quick and easy-to-use procedure is available that allows for the detection of peri-articular fluid accumulation and joint effusions. However, it cannot distinguish between hyperinflammation and septic arthritis, as both show similar findings.

If infection is suspected, a conventional radiograph (2 plains) of the affected joint should also be carried out. This allows for assessment of any bony changes (e.g., osteolysis and osteophytes), as well as the evaluation of a physiological joint position and possible implants.

Extended diagnostic imaging with computed tomography (CT) or magnetic resonance imaging (MRI, with, i.v. injection of contrast medium) helps to further investigate

the involvement of peri-articular soft-tissue structures and determination of an abscess. Positron emission tomography (PET)-CT and leukocyte scintigraphy are indicated to clarify unclear constellations of infection, especially in cases with unclear infection parameters, but are not used as a primary detection tool for joint infections.

The essential diagnostic tool for a suspected joint infection is the joint puncture. A sonographically assisted puncture is recommended and allows the controlled needle placement of the target area [2]. The procedure should be performed under sterile conditions (special room, disinfection, mouth protection, sterile gloves, and sterile drape). Afterward, the joint fluid sample should be assessed macroscopically (serous, clear, cloudy, and bloody) and then used for further determination of cell count, gram staining, microscopy, and extended microbiological diagnostics.

If an acute infection is suspected, cell count, macroscopic assessment, and microscopy after gram staining help to make a quick diagnosis (within hours) and support a quick decision-making process for further treatment (Fig. 1).

The interpretation of the joint fluid sample can be done according to Trampuz et al. [74] and Stutz et al. [73], who proposed the following criteria: the main distinctive feature between reactive and septic arthritis is the number of cells. If this is greater than 20,000/μl, there is a high probability of an infectious event (Table 3). However, there are some limitations to these criteria. The cell count must be interpreted with regard to the individual patient, i.e., a leukocyte

Prio	Tube	Min. volume	Purpose		Target Institute	
1	EDTA tube 5ml *red*	2ml	Cell count		Clinical chemistry	
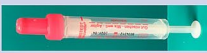

2	Blood culture Anaerobic/aerobic	1ml each	Cultivation		Microbiology	

3	Sterile tube	0,5ml	cytological and cristal analysis		Pathology	

4	Sterile syringe	1ml	Cultivation/ Gram-staining	native	Microbiology	

5	Sterile tube	1ml	Research	Informed consent required	Research Lab	

Fig. 1 Priority protocol for suspected joint infections. Depending on the amount of joint fluid, the user should start with priority 1 and then follow the list. This specific protocol allows for easy handling

with information about the amount, the purpose, the tube, and the target institute for analysis

count of 15,000/ μ L can already be considered critical if an intraarticular implant is present (anchor or suture material) and the cut-off value due to presence of joint replacements is even more strict (physiological < 2800 leukocytes/ μ L). Additionally, in patients with immunosuppression, the leucocyte count may not be elevated and therefore mask a joint infection.

This interpretation is also supported by the systematic review of Margaretten et al. [48] who showed that a progressively higher synovial white blood cell (WBC) count increased the likelihood of septic arthritis (Table 4). Additionally, they could show the importance of polymorphonuclear cells with an increased likelihood for septic arthritis when the percentage of polymorphonuclear cells is at least 90% (LR 3.4; 95% CI 2.8–4.2) [48]. If the polymorphonuclear cells are less than 90%, the likelihood decreased (LR 0.34; 95% CI 0.25–0.47) [48].

The negative results after cultivation, for assessment of joint fluid pathogens in the sample, do not necessarily exclude an infection. This also applies to the long-term cultivation (14 days and longer) [35].

Further microbiological diagnostics

In addition to the initially obtained joint fluid sample, revision arthroscopies should also collect at least 5 (tissue) samples for further microbiological investigation. The sensitivity for a germ detection is significantly increased with tissue samples compared to joint fluid only [87]. It should also be noted that bacterial detection is significantly less frequent with an ongoing antibiotic therapy. Therefore, if a joint infection is suspected, the main aim is to check for pathogens before starting an empirical i.v. antibiotic therapy. If the situation requires an implant removal during the revision surgery, it is recommended to prepare the implant(s) for

an additional microbiological assessment using sonication. The sensitivity and specificity of sonication exceeds that of tissue biopsies (79% versus 61% for tissue biopsy) with a high specificity of 99% in total joint explants [59].

Additionally, positive microbiological results should also be interpreted with regards to a possible false-positive result and be discussed with the microbiologist and infectious disease specialist.

In any case, a long-term culture (at least 14 days) of the samples is recommended, as some pathogens can only be detected after this time period of cultivation. Specifically, *Cutibacterium acnes* is frequently detected in shoulder joint infections [49]. In state-of-the-art microbiological institutes, 16S ribosomal RNA PCR (polymerase chain reaction) can be used as a reliable (high sensitivity) and fast diagnostic tool that allows the detection of a broad range of pathogens with pathogen-specific PCR [46].

Classification of septic arthritis

Several classifications are available which evaluate the joint infection according to pathological, anatomical [25], clinical [73], or arthroscopic [30] aspects. The most frequently used classification with clinical relevance is the classification according to Gächter (Table 5, Fig. 2).

Therapeutic approach

If an infection is confirmed or suspected, an early arthroscopic joint irrigation and joint debridement should be performed (Fig. 2). The patient should be operated on within a few hours, if the patient has intervention-related fever and/or an increased cell-count analysis after joint puncture.

If a high-grade joint infection is already confirmed at the time of diagnosis (Gächter stage 4) by osteolysis using conventional radiography, an open procedure should be considered (Fig. 3) [27].

At least five tissue samples should be obtained intraoperatively before starting a calculated antibiotic therapy. In addition, the histological examination is essential to support the diagnosis and to differentiate between septic arthritis between non-infectious joint pathologies (e.g., gout arthropathy) [39].

Table 4 Likelihood ratio of septic arthritis according to the synovial white blood cell count (LR = likelihood ratio, CI = confidence interval) [48]

Synovial WBC count	
< 25.000 μ L	LR 0.32; 95% CI 0.23–0.43
> 25.000 μ L	LR 2.90; 95% CI 2.5–3.4
> 50 000/ μ L	LR 7.70; 95% CI 5.7–11.0
> 100 000/ μ L	LR 28.0; 95% CI 12.0–66.0

Table 5 Classification of a joint infection according to Gächter [30]

- I. Cloudy effusion, synovialitis, and possible petechial bleeding—no visible changes on radiographs
- II. Clear synovialitis, putrid effusion, and fibrin deposits (Fig. 1a, b)—no visible changes on radiographs
- III. Villi formation ("bath sponge") and chambering—beginning of cartilage damage with no visible changes on radiographs
- IV. Aggressive synovial infiltration with undermining of the cartilage—radiological: osteolysis and cysts

Fig. 2 **a** Early detected knee joint infection after arthroscopy (Gächter type I) with clear synovialitis, and **b** shoulder joint infection after arthroscopic irrigation, before debridement (Gächter type II) with clear synovialitis and petechial bleeding in the anterior joint compartment with fibrin deposits



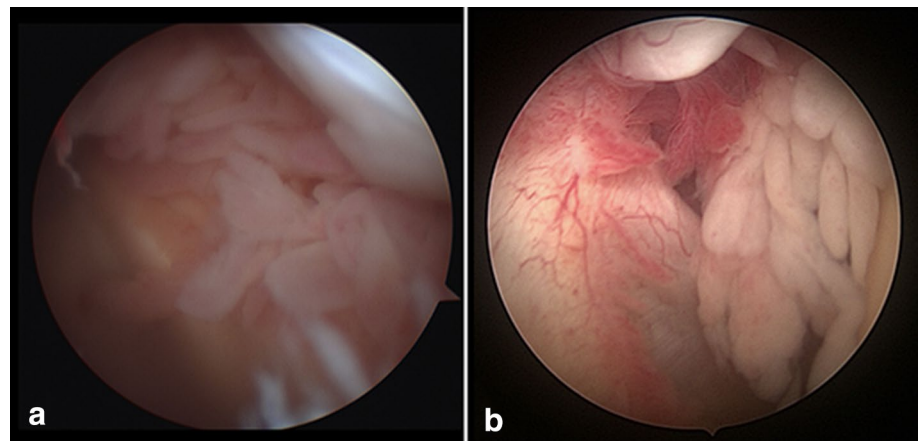

Surgical therapy

During revision, extensive lavage, debridement with synovectomy and hemostasis should be performed. Necrotic tissue or pannus tissue should be carefully removed.

In acute infections that are described in most arthroscopic case, an implant-retaining strategy with irrigation, debridement, and synovectomy followed by anti-biofilm antibiotic treatment should be targeted. In the case of chronic infections, complete hardware removal is necessary in most cases.

The surgical strategy aims to proceed according to the stage of the infection (Gächter I–IV). In the further post-operative course, a "second look" may be necessary. This mainly depends upon clinical signs and laboratory parameters. The intra-articular drain can give information about the joint fluid (clear or cloudy) and the infection blood parameters should drop after surgery (CRP, leucocytes, PCT) during antibiotic administration.

In the case of severe infection with residual infection parameters, a second surgery is required. It cannot be confirmed whether the repeated biopsy during the "second look" is clinically meaningful. Therefore, no recommendation can be made, as an ongoing antibiotic therapy will have a major impact on the microbiological results.

The intraoperative lavage should be carried out with a sufficient fluid volume (6 L of NaCl recommended). Antiseptics such as iodine-containing solutions, chlorhexidine, or hydrogen peroxide have good antimicrobial effects, but must not be used during surgical joint intervention due to their high chondrotoxicity that could lead to advanced chondrolysis [60, 63].

Drainage (with suction) is recommended to control the remaining intraarticular fluid and to have a direct visualization of the fluid itself, which may help to evaluate the post-operative clinical course [41]. The application of a suction–irrigation drainage or the application of a vacuum dressing is not recommended for intra-articular infections.

Antibiotic therapy

The administration of intra-articular antibiotics is not recommended, since the local effect level with systemic administration is above the minimum inhibitory concentration [52]. Additionally, there may also be an increased chondrotoxicity when administered locally.

Following adequate tissue and joint fluid collection, a calculated systemic antibiotic therapy must be started intravenously. In the absence of other risk factors, a second-generation cephalosporin is recommended for an antibiotic therapy of joint infections. However, newer strategies suggest the expansion of the calculated antibiotic therapy and the "hit hard and early" strategy. This will include the i.v. application of piperacillin/tazobactam (3 g) or amoxicillin/clavulanic acid (2.2 g) three times a day [31, 77]. Particularly in cases of acute infections with the intention to preserve implants, a biofilm effective antibiotic, such as rifampicin (dry wounds), in combination with the calculated antibiotics is recommended [86].

After receiving the antibiogram, the specific antibiotic therapy should be performed. The choice of antibiotic, as well as the method of application (i.v. vs. p.o.) and duration of the therapy, always depend upon accompanying factors. These can be the duration and severity of the infection, as well as accompanying diseases of the patient [31]. Special therapy regimes must be implemented when detecting multi-resistant bacteria and a special attention is required for rifampicin and ciprofloxacin resistant bacteria, due to their importance in treating biofilms. Therefore, an interdisciplinary cooperation between multiple faculties is recommended to find the best treatment for the patient.

Aftercare

During the duration of post-operative care, the passive mobilization of the joint is of high importance and joints should not be immobilized [43]. After removing the

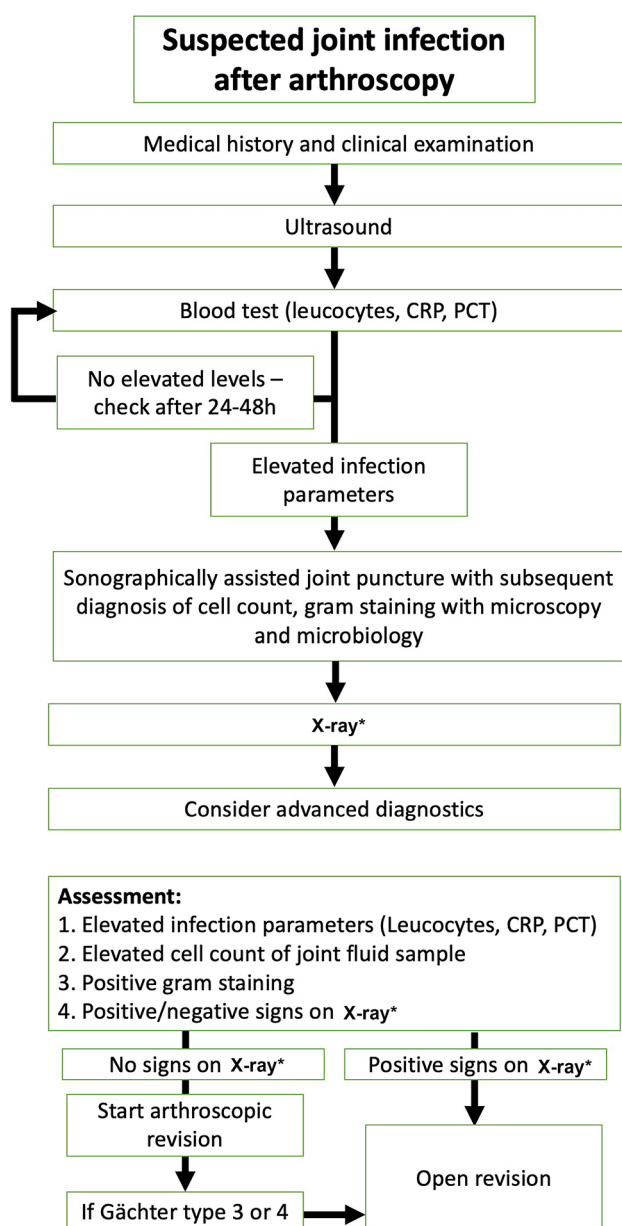

Fig. 3 Algorithm for suspected joint infection after arthroscopy. In cases with indwelling implants, it is important to distinguish between an acute and chronic infection (see Table 4) in regard to implant preservation or removal (* in chronic cases mandatory, in acute cases helpful to identify implants and their position in case of surgery and subsequent removal if patient is not known to the presenting surgeon)

drainage and the recovery of the infection parameters, a more passive-assistive therapy can be started. With further control of the infections and improvement of joint conditions, active mobilization can be started. The further rehabilitation treatment is then based on the intraoperative findings and the reconstructive procedures during surgery.

Conclusions

In conclusion, septic arthritis is a significant complication after arthroscopic surgery. A major challenge in diagnostics is the differentiation of the post-operative status between a non-infected hyperinflammatory joint versus septic arthritis. Therefore, joint puncture for microbiological evaluation and particularly for fast leukocyte cell-count diagnostics is advocated. A cell count of more than 2.000 leukocyte/ μ l with more than 70% of polymorphonuclear cells is the generally accepted threshold for septic arthritis. The therapy is based on an arthroscopic or open surgical approach in combination with an adequate antibiotic therapy for 6–12 weeks.

Acknowledgements We would like to thank Dr. Girish Pattappa, being a native English speaker, for proofreading the manuscript.

Funding Open Access funding enabled and organized by Projekt DEAL.

Declarations

Conflict of interest The authors declare that they have no conflict of interest.

Ethical approval This article does not contain any studies with human participants or animals performed by any of the authors.

Open Access This article is licensed under a Creative Commons Attribution 4.0 International License, which permits use, sharing, adaptation, distribution and reproduction in any medium or format, as long as you give appropriate credit to the original author(s) and the source, provide a link to the Creative Commons licence, and indicate if changes were made. The images or other third party material in this article are included in the article's Creative Commons licence, unless indicated otherwise in a credit line to the material. If material is not included in the article's Creative Commons licence and your intended use is not permitted by statutory regulation or exceeds the permitted use, you will need to obtain permission directly from the copyright holder. To view a copy of this licence, visit <http://creativecommons.org/licenses/by/4.0/>.

References

1. Ahn JH, Park D, Park YT, Park J, Kim YC (2019) What should we be careful of ankle arthroscopy? J Orthop Surg (Hong Kong) 27:2309499019862502
2. Aly AR, Rajasekaran S, Ashworth N (2015) Ultrasound-guided shoulder girdle injections are more accurate and more effective than landmark-guided injections: a systematic review and meta-analysis. Br J Sports Med 49:1042–1049
3. Ascione T, Balato G, Mariconda M, Rosa D, Rizzo M, Pagliano P (2019) Post-arthroscopic septic arthritis of the knee. Analysis of the outcome after treatment in a case series and systematic literature review. Eur Rev Med Pharmacol Sci 23:76–85
4. Athwal GS, Sperling JW, Rispoli DM, Cofield RH (2007) Deep infection after rotator cuff repair. J Shoulder Elbow Surg 16:306–311

5. Balato G, Di Donato SL, Ascione T, D'Addona A, Smeraglia F, Di Vico G et al (2017) Knee septic arthritis after arthroscopy: incidence, risk factors, functional outcome, and infection eradication rate. *Joints* 5:107–113
6. Barzaga RA, Nowak PA, Cunha BA (1991) *Escherichia coli* septic arthritis of a shoulder in a diabetic patient. *Heart Lung* 20:692–693
7. Bauer T, Boisrenoult P, Jenny JY (2015) Post-arthroscopy septic arthritis: current data and practical recommendations. *Orthop Traumatol Surg Res* 101:S347–350
8. Beredjikian PK, Bozentka DJ, Leung YL, Monaghan BA (2004) Complications of wrist arthroscopy. *J Hand Surg Am* 29:406–411
9. Blazquez Martin T, Iglesias Duran E, San Miguel Campos M (2016) Complications after ankle and hindfoot arthroscopy. *Rev Esp Cir Ortop Traumatol* 60:387–393
10. Boddapati V, Fu MC, Nwachukwu BU, Camp CL, Spiker AM, Williams RJ et al (2020) Procedure length is independently associated with overnight hospital stay and 30-day readmission following anterior cruciate ligament reconstruction. *Knee Surg Sports Traumatol Arthrosc* 28:432–438
11. Boddapati V, Fu MC, Schairer WW, Ranawat AS, Dines DM, Taylor SA et al (2018) Increased shoulder arthroscopy time is associated with overnight hospital stay and surgical site infection. *Arthroscopy* 34:363–368
12. Bohu Y, Klouche S, Herman S, de Pamphilis O, Gerometta A, Lefevre N (2019) Professional athletes are not at a higher risk of infections after anterior cruciate ligament reconstruction: incidence of septic arthritis, additional costs, and clinical outcomes from the French prospective anterior cruciate ligament study (FAST) cohort. *Am J Sports Med* 47:104–111
13. Bonnaire F, Weber A (2014) S1-Leitlinie 012/010: Bakterielle Gelenkinfektionen. Association of the Scientific Medical Societies in Germany, registry number 012—010, <https://www.awmf.org/leitlinien/detail/II/012-010.html>
14. Brophy RH, Wright RW, Huston LJ, Nwosu SK, Group MK, Spindler KP (2015) Factors associated with infection following anterior cruciate ligament reconstruction. *J Bone Jt Surg Am* 97:450–454
15. Burks RT, Friederichs MG, Fink B, Luker MG, West HS, Greis PE (2003) Treatment of post-operative anterior cruciate ligament infections with graft removal and early reimplantation. *Am J Sports Med* 31:414–418
16. Byrd JWT, Bardowski EA, Civils AN, Parker SE (2019) The safety of hip arthroscopy within 3 months of an intra-articular injection. *J Bone Jt Surg Am* 101:1467–1469
17. Camp CL, Cancienne JM, Degen RM, Dines JS, Altchek DW, Werner BC (2017) Factors that increase the risk of infection after elbow arthroscopy: analysis of patient demographics, medical comorbidities, and steroid injections in 2,704 medicare patients. *Arthroscopy* 33:1175–1179
18. Cancienne JM, Brockmeier SF, Carson EW, Werner BC (2018) Risk factors for infection after shoulder arthroscopy in a large medicare population. *Am J Sports Med* 46:809–814
19. Cancienne JM, Mahon HS, Dempsey IJ, Miller MD, Werner BC (2017) Patient-related risk factors for infection following knee arthroscopy: an analysis of over 700,000 patients from two large databases. *Knee* 24:594–600
20. Clarke MT, Arora A, Villar RN (2003) Hip arthroscopy: complications in 1054 cases. *Clin Orthop Relat Res* 406:84–88
21. Clement RC, Haddix KP, Creighton RA, Spang JT, Tennant JN, Kamath GV (2016) Risk factors for infection after knee arthroscopy: analysis of 595,083 cases from 3 United States Databases. *Arthroscopy* 32:2556–2561
22. Connaughton A, Childs A, Dylewski S, Sabesan VJ (2014) Bio-film disrupting technology for orthopedic implants: what's on the horizon? *Front Med (Lausanne)* 1:22
23. Cvetanovich GL, Chalmers PN, Levy DM, Mather RC 3rd, Harris JD, Bush-Joseph CA et al (2016) Hip arthroscopy surgical volume trends and 30-day post-operative complications. *Arthroscopy* 32:1286–1292
24. Day M, Westermann R, Duchman K, Gao Y, Pugely A, Bollier M et al (2018) Comparison of short-term complications after rotator cuff repair: open versus arthroscopic. *Arthroscopy* 34:1130–1136
25. Draijer F, Lorentzen T, Nissen R, Havemann D (1994) Die funktionelle Behandlung des operierten Kniegelenkempyems. *Unfallchirurg* 97:273–277
26. Du JY, Knapik DM, Trivedi NN, Sivasundaram L, Mather RC 3rd, Nho SJ et al (2019) Unplanned admissions following hip arthroscopy: incidence and risk factors. *Arthroscopy* 35:3271–3277
27. Enderle E, Frosch KH (2013) Stage-dependent arthroscopic treatment of knee joint infections. *Oper Orthop Traumatol* 25:225–235
28. Epstein DM, Black BS, Sherman SL (2015) Anterior ankle arthroscopy: indications, pitfalls, and complications. *Foot Ankle Clin* 20:41–57
29. Ferkel RD, Small HN, Gittins JE (2001) Complications in foot and ankle arthroscopy. *Clin Orthop Relat Res* 391:89–104
30. Gächter A (1994) Gelenkinfekt - Arthroskopische Spülungsbehandlung - Hints und Tricks. *Arthroskopie* 7:98–101
31. Garrigues GE, Zmistowski B, Cooper AM, Green A, Group ICMS (2019) Proceedings from the 2018 International Consensus Meeting on Orthopedic Infections: management of periprosthetic shoulder infection. *J Shoulder Elbow Surg* 28:S67–S99
32. Griffin DR, Dickenson EJ, Wall PDH, Achana F, Donovan JL, Griffin J et al (2018) Hip arthroscopy versus best conservative care for the treatment of femoroacetabular impingement syndrome (UK FASHIoN): a multicentre randomised controlled trial. *Lancet* 391:2225–2235
33. Group M, Brophy RH, Wright RW, Huston LJ, Haas AK, Allen CR, et al. (2020) Rate of infection following revision anterior cruciate ligament reconstruction and associated patient- and surgeon-dependent risk factors: Retrospective results from MOON and MARS data collected from 2002 to 2011. *J Orthop Res* 39(2):274–280
34. Hartwell MJ, Morgan AM, Johnson DJ, Nicolay RW, Selley RS, Tjong VK et al (2020) Risk factors for 30-day readmission following hip arthroscopy. *Knee Surg Sports Traumatol Arthrosc* 28:1290–1295
35. Hecker A, Jungwirth-Weinberger A, Bauer MR, Tondelli T, Uckay I, Wieser K (2020) The accuracy of joint aspiration for the diagnosis of shoulder infections. *J Shoulder Elbow Surg* 29:516–520
36. Hoel RJ, Mittelsteadt MJ, Samborski SA, Bohn DC (2018) Preoperative antibiotics in wrist arthroscopy. *J Hand Surg Am* 43(987–991):e981
37. Indelli PF, Dillingham M, Fanton G, Schurman DJ (2002) Septic arthritis in post-operative anterior cruciate ligament reconstruction. *Clin Orthop Relat Res* 398:182–188
38. Jensen AR, Cha PS, Devana SK, Ishmael C, Pauli Di, von Treuheim T, D'Oro A et al (2017) Evaluation of the trends, concomitant procedures, and complications with open and arthroscopic rotator cuff repairs in the medicare population. *Orthop J Sports Med* 5:2325967117731310
39. Jeon IH, Choi CH, Seo JS, Ko SH, Park JY (2006) Arthroscopic management of septic arthritis of the shoulder joint. *J Bone Jt Surg Am* 88:1802–1806
40. Johnson MW (2000) Acute knee effusions: a systematic approach to diagnosis. *Am Fam Physician* 61:2391–2400
41. Jung HJ, Song JH, Kekatpure AL, Adikrishna A, Hong HP, Lee WJ et al (2016) The use of continuous negative pressure after open debridement for septic arthritis of the shoulder. *Bone Jt J* 98-B:660–665

42. Kirchhoff C, Braunstein V, Buhmann Kirchhoff S, Oedekoven T, Mutschler W, Biberthaler P (2009) Stage-dependant management of septic arthritis of the shoulder in adults. *Int Orthop* 33:1015–1024
43. Kirchhoff C, Braunstein V, Paul J, Imhoff AB, Hinterwimmer S (2009) Septic arthritis as a severe complication of elective arthroscopy: clinical management strategies. *Patient Saf Surg* 3:6
44. Krutsch W, Zellner J, Zeman F, Nerlich M, Koch M, Pfeifer C et al (2017) Sports-specific differences in postsurgical infections after arthroscopically assisted anterior cruciate ligament reconstruction. *Knee Surg Sports Traumatol Arthrosc* 25:3878–3883
45. Leclercq C, Mathoulin C, Members of E (2016) Complications of wrist arthroscopy: a multicenter study based on 10,107 arthroscopies. *J Wrist Surg* 5:320–326
46. Levy PY, Fenollar F (2012) The role of molecular diagnostics in implant-associated bone and joint infection. *Clin Microbiol Infect* 18:1168–1175
47. Malviya A, Raza A, Jameson S, James P, Reed MR, Partington PF (2015) Complications and survival analyses of hip arthroscopies performed in the national health service in England: a review of 6,395 cases. *Arthroscopy* 31:836–842
48. Margaretten ME, Kohlwe J, Moore D, Bent S (2007) Does this adult patient have septic arthritis? *JAMA* 297:1478–1488
49. Mook WR, Klement MR, Green CL, Hazen KC, Garrigues GE (2015) The incidence of propionibacterium acnes in open shoulder surgery: a controlled diagnostic study. *J Bone Jt Surg Am* 97:957–963
50. Mouzopoulos G, Fotopoulos VC, Tzurbakis M (2009) Septic knee arthritis following ACL reconstruction: a systematic review. *Knee Surg Sports Traumatol Arthrosc* 17:1033–1042
51. Musso AD, McCormack RG (2005) Infection after ACL reconstruction: what happens when cultures are negative? *Clin J Sport Med* 15:381–384
52. Nelson JD (1971) Antibiotic concentrations in septic joint effusions. *N Engl J Med* 284:349–353
53. Nwachukwu BU, McFeely ED, Nasreddine AY, Krcik JA, Frank J, Kocher MS (2011) Complications of hip arthroscopy in children and adolescents. *J Pediatr Orthop* 31:227–231
54. Parnes N, DeFranco M, Wells JH, Higgins LD, Warner JJ (2013) Complications after arthroscopic revision rotator cuff repair. *Arthroscopy* 29:1479–1486
55. Pauzenberger L, Grieb A, Hexel M, Laky B, Anderl W, Heuberger P (2017) Infections following arthroscopic rotator cuff repair: incidence, risk factors, and prophylaxis. *Knee Surg Sports Traumatol Arthrosc* 25:595–601
56. Pfeifer CG, Voss A, Alt V (2020) Komplikationsmanagement der infizierten Schulter. *Arthroskopie* 33:143–148
57. Rahl MD, LaPorte C, Steinel GK, O'Connor M, Lynch TS, Menge TJ (2020) Outcomes after arthroscopic hip labral reconstruction: a systematic review and meta-analysis. *Am J Sports Med* 48:1748–1755
58. Randelli P, Castagna A, Cabitza F, Cabitza P, Arrigoni P, Denti M (2010) Infectious and thromboembolic complications of arthroscopic shoulder surgery. *J Shoulder Elbow Surg* 19:97–101
59. Renz N, Cabric S, Janz V, Trampuz A (2015) Sonication in the diagnosis of periprosthetic infections: significance and practical implementation. *Orthopade* 44:942–945
60. Rohner E, Kolar P, Seeger JB, Arnholdt J, Thiele K, Perka C et al (2011) Toxicity of antiseptics against chondrocytes: what is best for the cartilage in septic joint surgery? *Int Orthop* 35:1719–1723
61. Saltzman MD, Nuber GW, Gryzlo SM, Marecek GS, Koh JL (2009) Efficacy of surgical preparation solutions in shoulder surgery. *J Bone Jt Surg Am* 91:1949–1953
62. Sammer DM, Shin AY (2011) Arthroscopic management of septic arthritis of the wrist. *Hand Clin* 27:331–334
63. Schneider MM, Preiss S, Harder LP, Salzmann GM (2015) Destructive chondrolysis following intraarticular application of lavasorb (polihexanid) for treatment of knee empyema. *MMW Fortschr Med* 157:47–49
64. Schollin-Borg M, Michaelsson K, Rahme H (2003) Presentation, outcome, and cause of septic arthritis after anterior cruciate ligament reconstruction: a case control study. *Arthroscopy* 19:941–947
65. Schumann K, Buchmann S, Paul P, Imhoff A (2013) Infekt nach Arthroskopie. *Arthroskopie* 26:259–266
66. Schuster P, Schulz M, Immendoerfer M, Mayer P, Schlumberger M, Richter J (2015) Septic arthritis after arthroscopic anterior cruciate ligament reconstruction: evaluation of an arthroscopic graft-retaining treatment protocol. *Am J Sports Med* 43:3005–3012
67. Selles CA, d'Ailly PN, Schep NWL (2020) Patient-reported outcomes following arthroscopic triangular fibrocartilage complex repair. *J Wrist Surg* 9:58–62
68. Selles CA, Mulders MAM, Colaris JW, van Heijl M, Cleffken BI, Schep NWL (2020) Arthroscopic debridement does not enhance surgical treatment of intra-articular distal radius fractures: a randomized controlled trial. *J Hand Surg Eur* 45:327–332
69. Sethi PM, Sabetta JR, Stueck SJ, Horine SV, Vadasdi KB, Greene RT et al (2015) Presence of *Propionibacterium acnes* in primary shoulder arthroscopy: results of aspiration and tissue cultures. *J Shoulder Elbow Surg* 24:796–803
70. Sircana G, Passiatore M, Capasso L, Saccomanno MF, Maccauro G (2019) Infections in arthroscopy. *Eur Rev Med Pharmacol Sci* 23:279–287
71. Sonnery-Cottet B, Archbold P, Zayni R, Bortolletto J, Thauinat M, Prost T et al (2011) Prevalence of septic arthritis after anterior cruciate ligament reconstruction among professional athletes. *Am J Sports Med* 39:2371–2376
72. Stewart PS, Bjarnsholt T (2020) Risk factors for chronic biofilm-related infection associated with implanted medical devices. *Clin Microbiol Infect* 26:1034–1038
73. Stutz G (2005) Diagnostik und arthroskopische Therapie von Gelenkinfekten. *SFA Arthroskopie Aktuell* Nr 18:1–18
74. Trampuz A, Hanssen AD, Osmon DR, Mandrekar J, Steckelberg JM, Patel R (2004) Synovial fluid leukocyte count and differential for the diagnosis of prosthetic knee infection. *Am J Med* 117:556–562
75. Truntzer JN, Hoppe DJ, Shapiro LM, Abrams GD, Safran M (2017) Complication rates for hip arthroscopy are underestimated: a population-based study. *Arthroscopy* 33:1194–1201
76. Vopat BG, Lee BJ, DeStefano S, Waryasz GR, Kane PM, Gallacher SE et al (2016) Risk factors for infection after rotator cuff repair. *Arthroscopy* 32:428–434
77. Wang C, Lee YH, Siebold R (2014) Recommendations for the management of septic arthritis after ACL reconstruction. *Knee Surg Sports Traumatol Arthrosc* 22:2136–2144
78. Wang D, Camp CL, Ranawat AS, Coleman SH, Kelly BT, Werner BC (2017) The timing of hip arthroscopy after intra-articular hip injection affects post-operative infection risk. *Arthroscopy* 33(1988–1994):e1981
79. Weber AE, Harris JD, Nho SJ (2015) Complications in hip arthroscopy: a systematic review and strategies for prevention. *Sports Med Arthrosc Rev* 23:187–193
80. Werner BC, Cancienne JM, Burrus MT, Park JS, Perumal V, Cooper MT (2016) Risk of infection after intra-articular steroid injection at the time of ankle arthroscopy in a medicare population. *Arthroscopy* 32:350–354
81. Werner BC, Fashandi AH, Chhabra AB, Deal DN (2016) Effect of obesity on complication rate after elbow arthroscopy in a medicare population. *Arthroscopy* 32:453–457
82. Westermann RW, Pugely AJ, Ries Z, Amendola A, Martin CT, Gao Y et al (2015) Causes and predictors of 30-day readmission

- after shoulder and knee arthroscopy: an analysis of 15,167 cases. *Arthroscopy* 31(1035–1040):e1031
83. Wu M, Miller PE, Waters PM, Bae DS (2020) Early results of surgical treatment of triangular fibrocartilage complex tears in children and adolescents. *J Hand Surg Am* 45:449 e441–449 e449
84. Yeranossian MG, Arshi A, Terrell RD, Wang JC, McAllister DR, Petrigliano FA (2014) Incidence of acute post-operative infections requiring reoperation after arthroscopic shoulder surgery. *Am J Sports Med* 42:437–441
85. Yeranossian MG, Petrigliano FA, Terrell RD, Wang JC, McAllister DR (2013) Incidence of post-operative infections requiring reoperation after arthroscopic knee surgery. *Arthroscopy* 29:1355–1361
86. Zimmerli W, Sendi P (2017) Orthopaedic biofilm infections. *APMIS* 125:353–364
87. Zimmerli W, Trampuz A, Ochsner PE (2004) Prosthetic-joint infections. *N Engl J Med* 351:1645–1654

Publisher's Note Springer Nature remains neutral with regard to jurisdictional claims in published maps and institutional affiliations.